Technology and Health Care 31 (2023) 2381–2387 DOI 10.3233/THC-230002 IOS Press

Technical Note

A novel dice-inspired multifunctional 3D printing guided splint for minimally invasive access cavity preparation and canal orifice identification

Jiaqi Wu $^{\rm a},$ Modi Heng $^{\rm b}$ and Yunyang Bai $^{\rm c,d,e,f,*}$

^aFirst Clinical Division, School and Hospital of Stomatology, Peking University, Beijing, China ^bDental Laboratory Center, School and Hospital of Stomatology, Peking University, Beijing, China ^cDepartment of Geriatric Dentistry, School and Hospital of Stomatology, Peking University, Beijing, China

^dNational Center for Stomatology, School and Hospital of Stomatology, Peking University, Beijing, China ^eNational Clinical Research Center for Oral Diseases, School and Hospital of Stomatology, Peking University, Beijing, China

^fNational Engineering Research Center of Oral Biomaterials and Digital Medical Devices, School and Hospital of Stomatology, Peking University, Beijing, China

Received 2 January 2023 Accepted 18 April 2023

Abstract.

BACKGROUND: The minimally invasive endodontics could retain more peri-cervical dentin (PCD) and other important dental structures, thus realizing the minimal loss of teeth structures and preserving the strength and function of the endodontically treated tooth (ETT). The search for abnormal root canals or calcified root canals could be quite time-consuming and increase the risk of perforation.

OBJECTIVE: This study introduced a novel multifunctional 3D printing guided splint inspired by the dice, which can achieve the minimally invasive access cavity preparation and canal orifice identification.

METHOD: Data were collected from an outpatient with dens invaginatus. Cone-beam Computed Tomography (CBCT) revealed a type III invagination. The CBCT data of the patient were imported into a computer-aided design (CAD) software (Exocad 3.0; Exocad GmbH) for the 3D reconstruction of jaw bones and teeth. The dice-inspired 3D printing guided splint consists of the sleeve and guided splint. The sleeve with minimal invasive opening channel and orifice locating channel were designed with a reverse-engineering software (Geomagic Wrap 2021). The reconstructed models in the Standard Template Library (STL) format were imported into a CAD software. The design of the template was aided by the dental CAD software in Splint Design Mode. The sleeve and splint were exported into the STL files separately. A 3D printer (ProJet[®] 3600 3D Systems) was used to separately generate the sleeve and guided splint, and was made by stereolithography and processed in a medical resin (VisiJet M3 StonePlast).

^{*}Corresponding author: Yunyang Bai, Department of Geriatric Dentistry, School and Hospital of Stomatology, Peking University, Beijing, China. E-mail: baiyunyang@bjmu.edu.cn.

J. Wu et al. / A novel dice-inspired multifunctional 3D printing guided splint

RESULTS: The novel multifunctional 3D printing guided splint could be set in position. The opening side in the sleeve was selected and the sleeve was inserted in place. The minimal invasive opening was made in the crown of the tooth to access the pulp. The sleeve was draw out and turned to the orifice location side, and then inserted in place. The target orifice was located rapidly.

CONCLUSION: This novel dice-inspired multifunctional 3D printing guided splint allow dental practitioners to gain accurate, conservative, and safe cavity access from teeth with anatomical malformations. Complex operations might be carried out with less reliance on the operator's experience than with conventional access preparations. This novel dice-inspired multifunctional 3D printing guided splint would have a broad application in the dental field.

Keywords: Guided endodontics, minimally invasive endodontics, CAD, 3D printing

1. Introduction

Digital dentistry and additive manufacturing (AM) have advanced rapidly with astounding achievements. Additive manufacturing, also known as 3D printing, is capable of producing highly complex and refined structures. Additive manufacturing techniques such as Selective laser melting (SLM) and Stereolithography (SLA) have been used in dentistry for nearly 20 years. Endodontic applications for guided endodontics, guided removal of fiber post, autotransplantation and dental education are reported in the literatures [1–7].

Root canal treatment of teeth with canal malformations and obliteration is a challenging task for general dentists and endodontic specialists. The identification of abnormal root canals or calcified root canals could not only be quite time-consuming but also increase the risk of perforation. As a result, inspired by implantology protocols, some researchers have applied digital planning in endodontics [8]. However, due to functional limitations, the traditional endodontic template cannot meet the various demands of clinical practice and is difficult to extend. The multifunctional guided splint with extensibility features for endodontics has not been reported so far.

The minimally invasive endodontics involves the treatment and prevention of pulpal lesion and apical periodontitis, aiming to cause the minimal loss of teeth structures and retain more peri-cervical dentin (PCD) and other important structures. The endodontically treated tooth (ETT) will be strong and functional for the rest of the patient's life [9–11]. PCD has been defined as the dentin extending 4 mm above and below the level of alveolar bone [11]. Some researchers believed that the peri-cervical dentin was a key structure responsible for the retention rate of the teeth [10,12,13]. Infection control is the foundation for the treatment of irreversible pulpitis and apical periodontitis, which should be regarded as a higher pursuit of endodontic specialists and general practitioners to preserve healthier tooth structures and increase the long-term retention rate of the endodontically treated teeth.

The dice is a small cube with six equal square sides with a different number or note on each side. The novel multifunctional 3D printing guided splint described in this study was inspired by the dice, and it can be used for both the minimally invasive access cavity preparation and canal orifice identification. Access cavity preparation and canal orifice identification could be integrated in a multi-functional guided splint because the directions would change with rotation of the detachable part. The novel detachable guided splint consisting of the sleeve and guided splint could simultaneously realize minimally invasive access to cavity and orifice location.

2. Materials and methods

2.1. Design of the dice-inspired multifunctional 3D printing guided splint

Data were collected from an outpatient with dens invaginatus. The patient is a 32-year-old Asian

2382

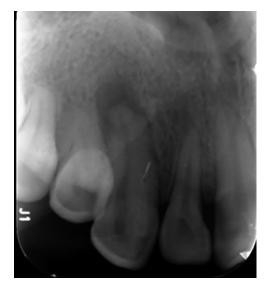

Fig. 1. Intraoral periapical radiographical examination of dens invaginatus on tooth 13.

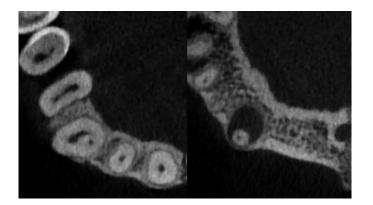

Fig. 2. Cone-beam computed tomographic (CBCT) radiographical examination of dens invaginatus on tooth 13. CBCT horizontal cross-section shows a periapical lesion and the presence of the dens evaginatus.

female who came to the clinic with a chief complaint of right maxillary canine root discoloration. During clinical examination, gingival recession was observed on the buccal tooth surface of right maxillary canine and obvious discoloration on the exposed root. The right maxillary canine showed no response to both cold and electrical pulp sensitivity testing. On the periapical film, radiographic appearance showed a large area of destructed periapical tissues (Fig. 1). Possible external root resorption was observed. Diagnosis tests revealed an apical chronic periodontitis on tooth 13 and a root canal treatment was recommended.

With the goal of explaining the internal anatomy of the affected tooth, a complementary radiographic examination was performed with CBCT (Newtom, Italy). CBCT revealed a type III invagination (Fig. 2). The Cone-beam Computed Tomography (CBCT) data of the patient were imported into a computer-aided design (CAD) software program (Exocad 3.0; Exocad GmbH) for the 3D reconstruction of jaw bones and teeth. The dice-inspired multifunctional 3D printing guided splint consists of the sleeve and guided splint. The sleeve with minimal invasive opening channel and orifice locating channel were designed with a

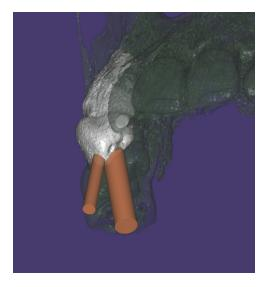

Fig. 3. Design of minimally invasive access cavity preparation and canal orifice identification.



Fig. 4. Design of the novel dice-inspired multifunctional 3D printing guided splint.

reverse-engineering software (Geomagic Wrap 2021) (Fig. 3). The reconstructed models in the Standard Template Library (STL) format were imported into a computer-aided design (CAD) software program (Exocad 3.0; Exocad GmbH). The design of the template was aided by the dental CAD software in Splint Design Mode. The sleeve and splint were exported into the STL files separately (Fig. 4).

2.2. Fabrication of the dice-inspired multifunctional 3D printing guided splint

A 3D printer (ProJet[®] 3600 3D Systems, Rock Hill, SC, USA) was used to separately generate the sleeve and guided splint, and was made by stereolithography and processed in a medical resin (VisiJet M3 StonePlast, Rock Hill, SC, USA) (Fig. 5).



Fig. 5. The novel dice-inspired multifunctional 3D printing guided splint was printed and placed stably.

2.3. Usage of the dice-inspired multifunctional 3D printing guided splint

The rubber dam was placed around the affected tooth to isolates $3\sim4$ teeth. Then the guided splint was set. The opening side in the sleeve was selected and the sleeve was inserted in place. The minimal invasive opening was made in the crown of the tooth to access the pulp. The orifice location was completed with the aid of the orifice location side after dental pulp removal. The sleeve was draw out and turned to the orifice location side, and then inserted in place. The target orifice was located rapidly.

3. Discussion

3D printing in dentistry could be classified into the following major categories: stereolithography apparatus (SLA), fused deposition modeling (FDM), MultiJet printing (MJP), PolyJet printing, ColorJet printing (CJP), digital light processing (DLP) and selective laser sintering (SLS) [14]. The SLA technology uses an ultraviolet (UV) laser to turn photosensitive resin into solid 3D objects, layer by layer. SLA was the earliest and the most commonly used technology employed in dentistry [15]. With the wide application of CBCT in the dental field, CBCT imaging become a more accurate data source for 3D printing applications and is of great significance for treatment of root canal calcification and malformation. CBCT has been applied in conjunction with professional software to evaluate the complex three-dimensional structure of root canals and confirm location and number of canals, providing more useful information for the predictable treatment plans [16–19].

This research introduced a novel 3D printing guided splint inspired by the dice, which could achieve the minimally invasive access cavity preparation and canal orifice identification. Combined with CBCT and 3D printing, the method has solved clinical problems. The inspiration was from the dice, and a multifunctional splint consisting of the special sleeve and guided splint was created. A dice owns six surfaces and controls three directions. Each direction is endowed with different function including minimal invasive opening and orifice location. The dice would be easily turned into next side after one side functioned. This novel dice-inspired multifunctional 3D printing guided splint had high inter-appointment repeatability and was less affected by the experience of the operators, which would boost the efficiency of RCT significantly.

Root canal treatment of teeth with canal malformations and obliteration remains a major challenge for both general dentist and endodontic specialists. The search for abnormal root canals or calcified root canals could both be quite time-consuming and increase the risk of perforation. In recent years, some clinicians reported that splint-guided or dynamic-navigation aided endodontic access showed promise as an option for treating calcified and malformed canals [20–23].

J. Wu et al. / A novel dice-inspired multifunctional 3D printing guided splint

In dental practice, access to a complex root canal system is of great significance. It could be a timeconsuming process even for an experienced endodontic specialist, let alone the general dentists. Once the treatment is attempted, misdirected instruments could result in root canal perforation, increasing iatrogenic complications. To this end, it is frequently at the cost of substantial tooth loss even if the canal is found [24]. Connert et al. reported that the guided endodontics access led to a more accurate and expeditious location of calcified root canals with significantly less dental hard tissue loss compared with the conventional approach [25,26]. Therefore, splint-guided or dynamic-navigation aided endodontic access can be better options in the clinical practice.

However, there are some limitations to this technique. It might be difficult to place the splint and bur into the guide simultaneously in the posterior region, especially for Asian patients. Guided endodontic treatment could be restricted to the interocclusal space. The sleeve could control three directions, so the target root canal cannot exceed the number of three. In addition, planning and manufacturing the template is time-consuming.

4. Conclusion

This novel dice-inspired multifunctional 3D printing guided splint allow dental practitioners to gain accurate, conservative, and safe cavity access from teeth with anatomical malformations. Complex operations might be carried out with less reliance on the operator's experience than with conventional access preparations.

Conflict of interest

The authors have no conflicts of interest relevant to this article.

Acknowledgments

This work was supported by the Research Foundation of the School and Hospital of Stomatology, Peking University (PKUSS20200111), the Clinical Research Foundation of Peking University School and Hospital of Stomatology (PKUSS-2023CRF101), and the Beijing Natural Science Foundation (7214274).

References

- Anssari Moin D, Derksen W, Verweij JP, van Merkesteyn R, Wismeijer D. A novel approach for computer-assisted template-guided autotransplantation of teeth with custom 3D designed/printed surgical tooling. An ex vivo proof of concept. J Oral Maxillofac Surg. 2016; 74(5): 895-902.
- [2] Anssari Moin D, Verweij JP, Waars H, van Merkesteyn R, Wismeijer D. Accuracy of computer-assisted template-guided autotransplantation of teeth with custom three-dimensional designed/printed surgical tooling: A cadaveric study. J Oral Maxillofac Surg. 2017; 75(5): 925 e1-e7.
- [3] Connert T, Zehnder MS, Weiger R, Kuhl S, Krastl G. Microguided endodontics: Accuracy of a miniaturized technique for apically extended access cavity preparation in anterior teeth. J Endod. 2017; 43(5): 787-90.
- [4] Zehnder MS, Connert T, Weiger R, Krastl G, Kuhl S. Guided endodontics: Accuracy of a novel method for guided access cavity preparation and root canal location. Int Endod J. 2016; 49(10): 966-72.
- [5] Liu R, Xie C, Sun M, Yu H. Guided removal of a fractured fiber post and immediate restoration with a digitally prefabricated titanium post-and-core and zirconia crown: A clinical report. J Prosthet Dent. 2021.

2386

- [6] Schwindling FS, Tasaka A, Hilgenfeld T, Rammelsberg P, Zenthofer A. Three-dimensional-guided removal and preparation of dental root posts-concept and feasibility. J Prosthodont Res. 2020; 64(1): 104-8.
- [7] Robberecht L, Chai F, Dehurtevent M, Marchandise P, Becavin T, Hornez JC, et al. A novel anatomical ceramic root canal simulator for endodontic training. Eur J Dent Educ. 2017; 21(4): e1-e6.
- [8] van der Meer WJ, Vissink A, Ng YL, Gulabivala K. 3D Computer aided treatment planning in endodontics. J Dent. 2016; 45: 67-72.
- [9] Gluskin AH, Peters CI, Peters OA. Minimally invasive endodontics: Challenging prevailing paradigms. Br Dent J. 2014; 216(6): 347-53.
- [10] Gutmann JL. Minimally invasive dentistry (Endodontics). J Conserv Dent. 2013; 16(4): 282-3.
- [11] Clark D, Khademi J. Modern molar endodontic access and directed dentin conservation. Dent Clin North Am. 2010; 54(2): 249-73.
- [12] Toure B, Faye B, Kane AW, Lo CM, Niang B, Boucher Y. Analysis of reasons for extraction of endodontically treated teeth: A prospective study. J Endod. 2011; 37(11): 1512-5.
- [13] Burklein S, Schafer E. Minimally invasive endodontics. Quintessence Int. 2015; 46(2): 119-24.
- [14] Kim GB, Lee S, Kim H, Yang DH, Kim YH, Kyung YS, et al. Three-dimensional printing: Basic principles and applications in medicine and radiology. Korean J Radiol. 2016; 17(2): 182-97.
- [15] Anderson J, Wealleans J, Ray J. Endodontic applications of 3D printing. Int Endod J. 2018; 51(9): 1005-18.
- [16] Patel S. The use of cone beam computed tomography in the conservative management of dens invaginatus: A case report. Int Endod J. 2010; 43(8): 707-13.
- [17] Kfir A, Telishevsky-Strauss Y, Leitner A, Metzger Z. The diagnosis and conservative treatment of a complex type 3 dens invaginatus using cone beam computed tomography (CBCT) and 3D plastic models. Int Endod J. 2013; 46(3): 275-88.
- [18] Venskutonis T, Plotino G, Juodzbalys G, Mickeviciene L. The importance of cone-beam computed tomography in the management of endodontic problems: A review of the literature. J Endod. 2014; 40(12): 1895-901.
- [19] Patel S, Brown J, Pimentel T, Kelly RD, Abella F, Durack C. Cone beam computed tomography in Endodontics a review of the literature. Int Endod J. 2019; 52(8): 1138-52.
- [20] Fonseca Tavares WL, Diniz Viana AC, de Carvalho Machado V, Feitosa Henriques LC, Ribeiro Sobrinho AP. Guided endodontic access of calcified anterior teeth. J Endod. 2018; 44(7): 1195-9.
- [21] Dianat O, Gupta S, Price JB, Mostoufi B. Guided endodontic access in a maxillary molar using a dynamic navigation system. J Endod. 2021; 47(4): 658-62.
- [22] Krug R, Volland J, Reich S, Soliman S, Connert T, Krastl G. Guided endodontic treatment of multiple teeth with dentin dysplasia: A case report. Head Face Med. 2020; 16(1): 27.
- [23] Byun C, Kim C, Cho S, Baek SH, Kim G, Kim SG, et al. Endodontic treatment of an anomalous anterior tooth with the aid of a 3-dimensional printed physical tooth model. J Endod. 2015; 41(6): 961-5.
- [24] Maia LM, de Carvalho Machado V, da Silva N, Brito Junior M, da Silveira RR, Moreira Junior G, et al. Case reports in maxillary posterior teeth by guided endodontic access. J Endod. 2019; 45(2): 214-8.
- [25] Connert T, Krug R, Eggmann F, Emsermann I, ElAyouti A, Weiger R, et al. Guided endodontics versus conventional access cavity preparation: A comparative study on substance loss using 3-dimensional-printed teeth. J Endod. 2019; 45(3): 327-31.
- [26] Connert T, Leontiev W, Dagassan-Berndt D, Kuhl S, ElAyouti A, Krug R, et al. Real-time guided endodontics with a miniaturized dynamic navigation system versus conventional freehand endodontic access cavity preparation: Substance loss and procedure time. J Endod. 2021; 47(10): 1651-6.